

Effect of cone-beam computed tomography voxel size on detection of vertical periodontal bone defects

Abstract:

Abstract text is present but is heavily obscured by a dense pattern of small, illegible characters and symbols, likely due to a scanning artifact or a placeholder image. The text is mostly illegible.

Biography

Dr. Eftekhar biography text is present but is heavily obscured by a dense pattern of small, illegible characters and symbols, likely due to a scanning artifact or a placeholder image. The text is mostly illegible.



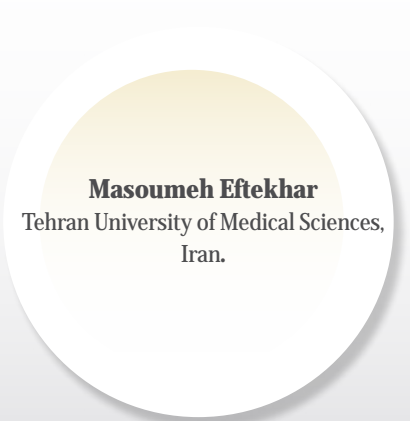

Received: February 16, 2023; **Accepted:** February 19, 2023; **Published:** July 10, 2023