

#### 5th World Congress on

#### Patient Safety, Health Care and Well-being

April 06<sup>th</sup>, 2023 | Webinar

ISSN:2471-9846

Rare and interesting case of choroidal melanoma presenting as a case of a congestive glaucoma le eye in 55 years old male patient.

Background:

Choroidal melanomas are one of the commonest intraocular tumours which are kind being malignant. Pigmented non pigmented more common in whites than blacks has an early Tendency for liver meratasis however if diagnosed and treated in time one prevent liver meratasis 6.5 per million in u s a and 7 per million in Denmark and oth

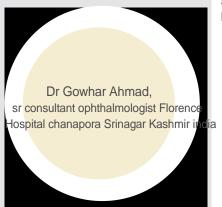

## 5<sup>th</sup> World Congress on Patient Safety, Health Care and Well-being

April 06<sup>th</sup>, 2023 | Webinar

ISSN:2471-9846



# 5<sup>th</sup> World Congress on Patient Safety, Health Care and Well-being

April 06<sup>th</sup>, 2023 | Webinar

ISSN:2471-9846

## 5<sup>th</sup> World Congress on Patient Safety, Health Care and Well-being

April 06<sup>th</sup>, 2023 | Webinar

ISSN:2471-9846

