



Journal of Gastrointestinal & Digestive System

- : C3, C4: NAD, L a a a : A a I G :
+ , A a I M: - .

His radiology included:

x- a a a
A a : a
, a , a
, a a : a a . C :
M a a . Pa a a a a a
a C a : a a a , -
a a a 1
a a (F 1).

C a a a a a a ,
a ; a a a a ,
a a a a , a a ,
a , a a a ,
a a .
Pa a a a a a
I / / a , a / a , 5-A A 3 /
a , xa 500 a , a 500 8
. A a a 1.5-2 / / a . H a
a , a a a a
a . H a a : CBC: BC : 8 / ³, H : 11 / (13-17
/) , MC : 101 (80-96) , P a : 533 / 3 (150-450/

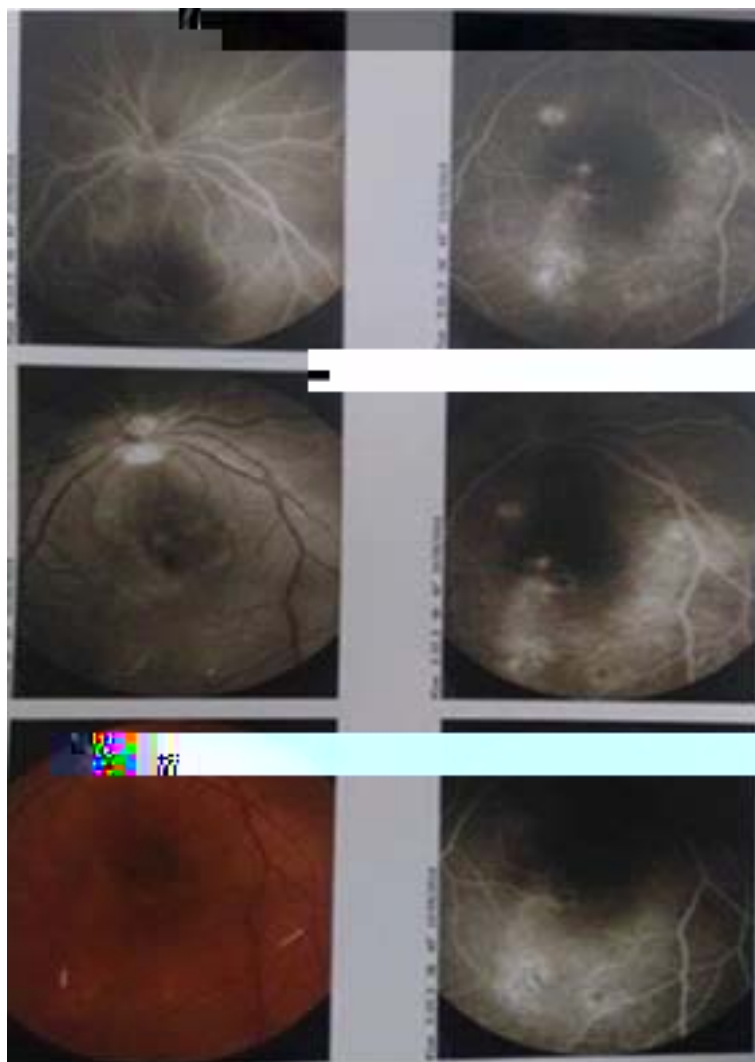

Figure 2: Ophthalmology consultation advised OCT scan of both eyes.

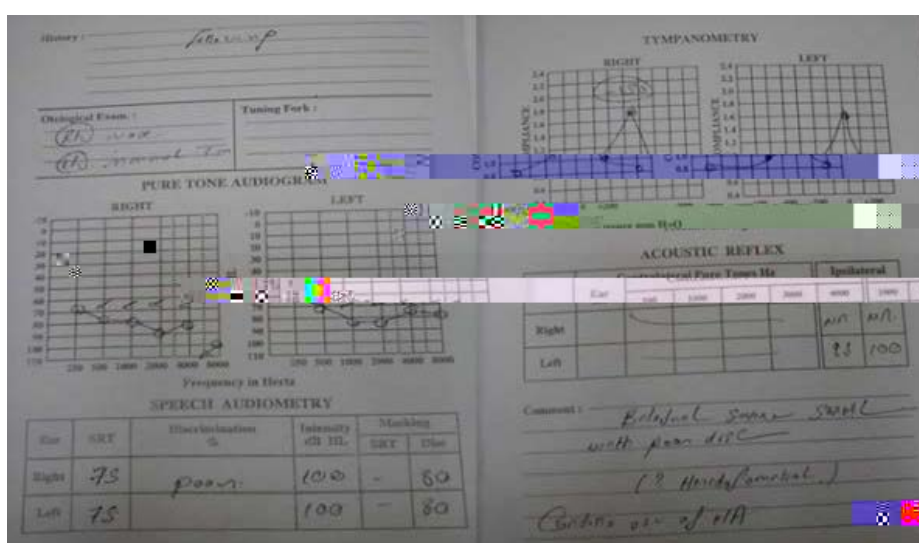

Figure 3: Biological sample of patient.

,
3, .
-10 . ,
.
,
.
.X
,
11 .
:

-
19. Kuczkowski J, Kozlowski J, Narozny W (2006) Acute autoimmune sensorineural hearing loss in pregnant women with Lesniowski-Crohn disease. *Otolaryngol Pol* 60:583-585.
 20. Akbayir N, Calis A, Alkim C, Sökmen HM, Erdem L, et al. (2005) Sensorineural hearing loss in patients with inflammatory bowel disease: A subclinical extraintestinal manifestation. *Dig Dis Sci* 50:1938-1945.
 21. Kumar B, Walsh R, Wilson P, Carlin WV (1997) Sensorineural hearing loss and ulcerative colitis. *J Laryngol Otol* 111:277-278.
 22. Herdman R, Hirari M, Ramsden R (1991) Autoimmune inner ear disease and ulcerative colitis. *J Laryngol Otol* 105:330-331.
 23. Orchard T, Jewel D (2004) Extraintestinal manifestations: skin, joints and mucocutaneous manifestations. *Inflammatory Bowel Disease*. 6th edition. Philadelphia: Saunders; 658-672.
 24. Jonathan SL, Robert Burakoff (2011) Extraintestinal Manifestations of Inflammatory Bowel Disease. *Gastroenterol Hepatol (NY)* 7: 235-241.